Normal cut-section of artery



Tear in artery wall



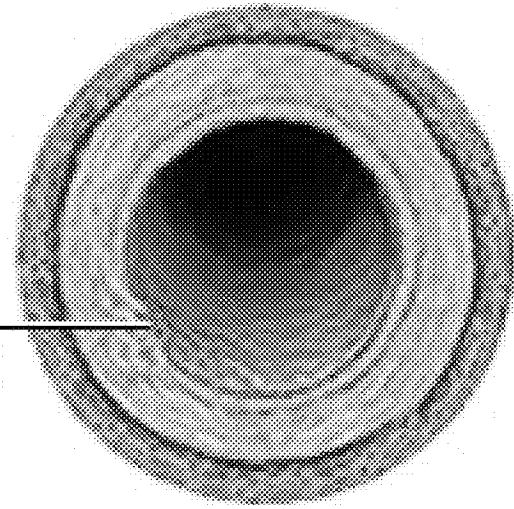

Fatty material is deposited in vessel wall



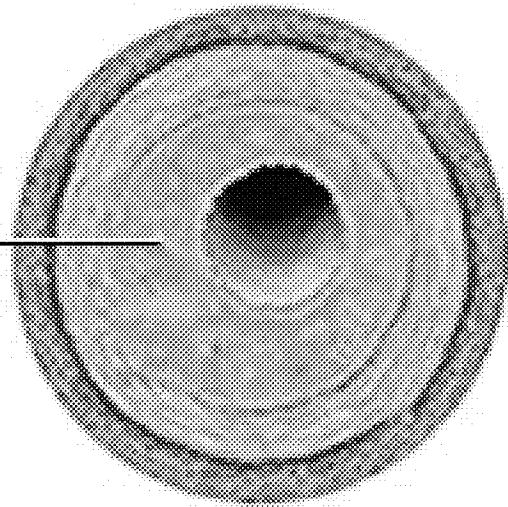

Narrowed artery becomes blocked by a blood clot



 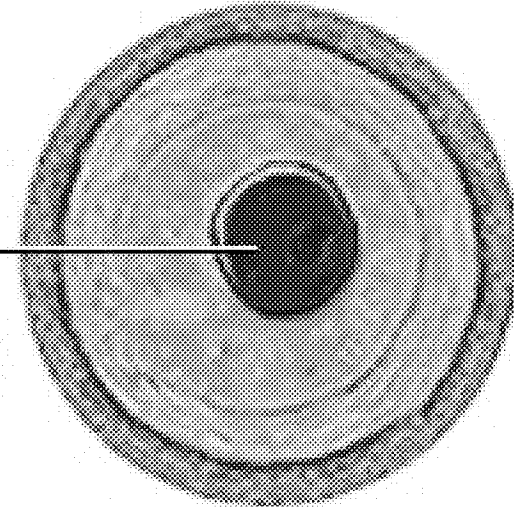 ADAM.